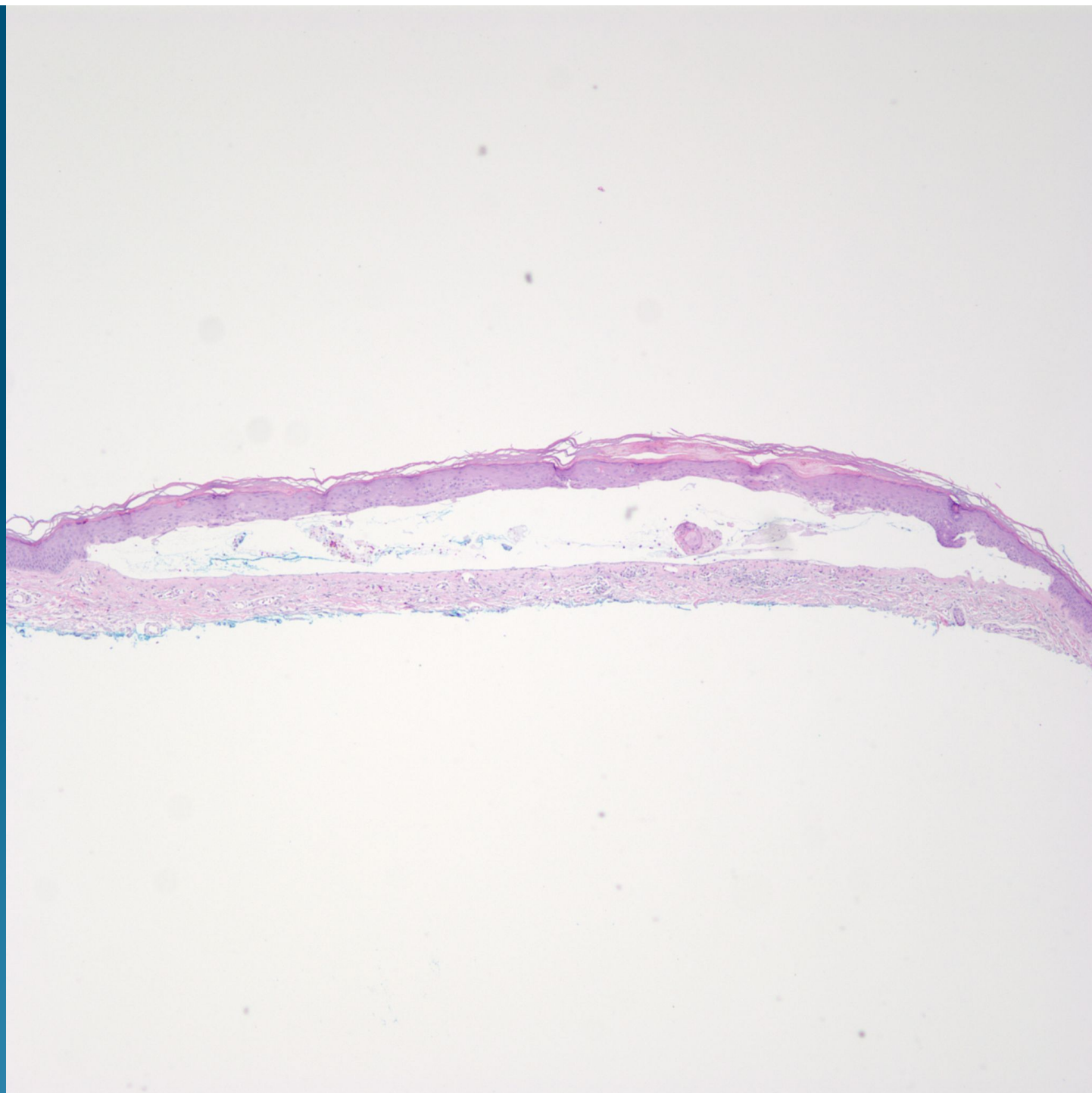
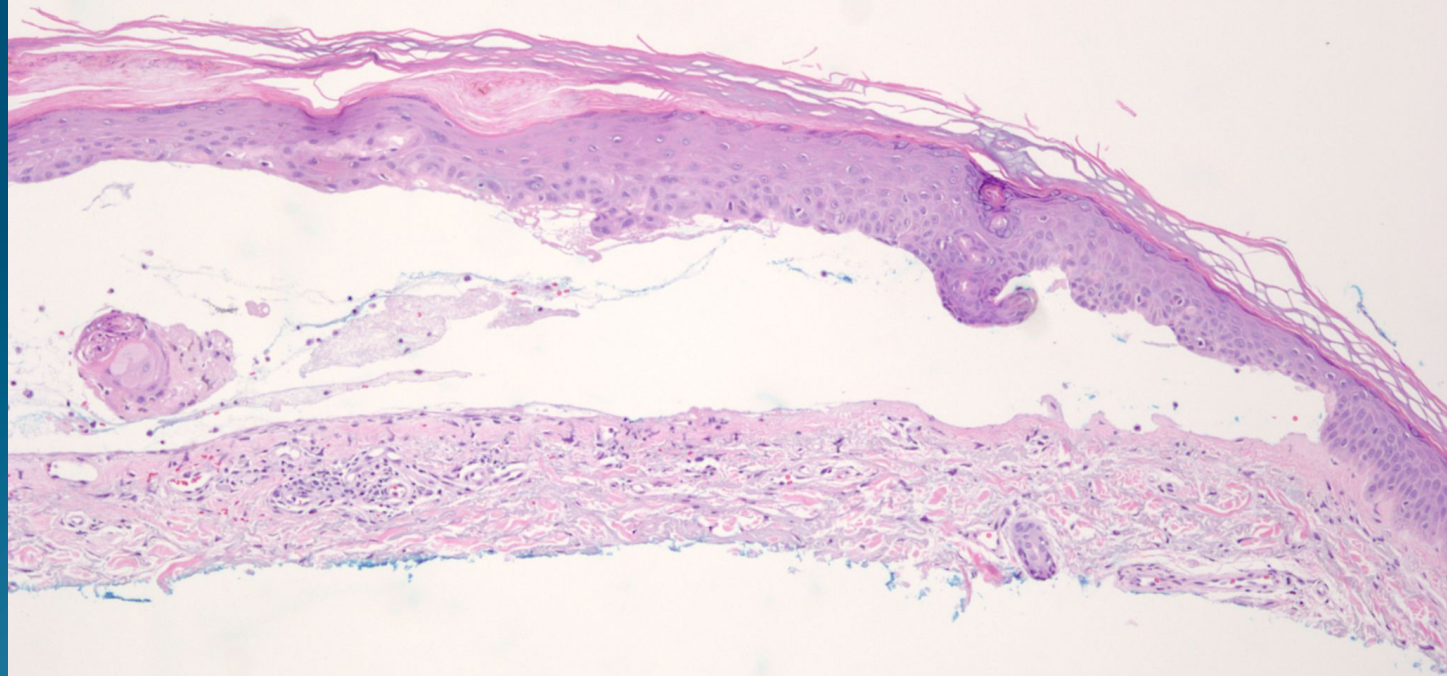
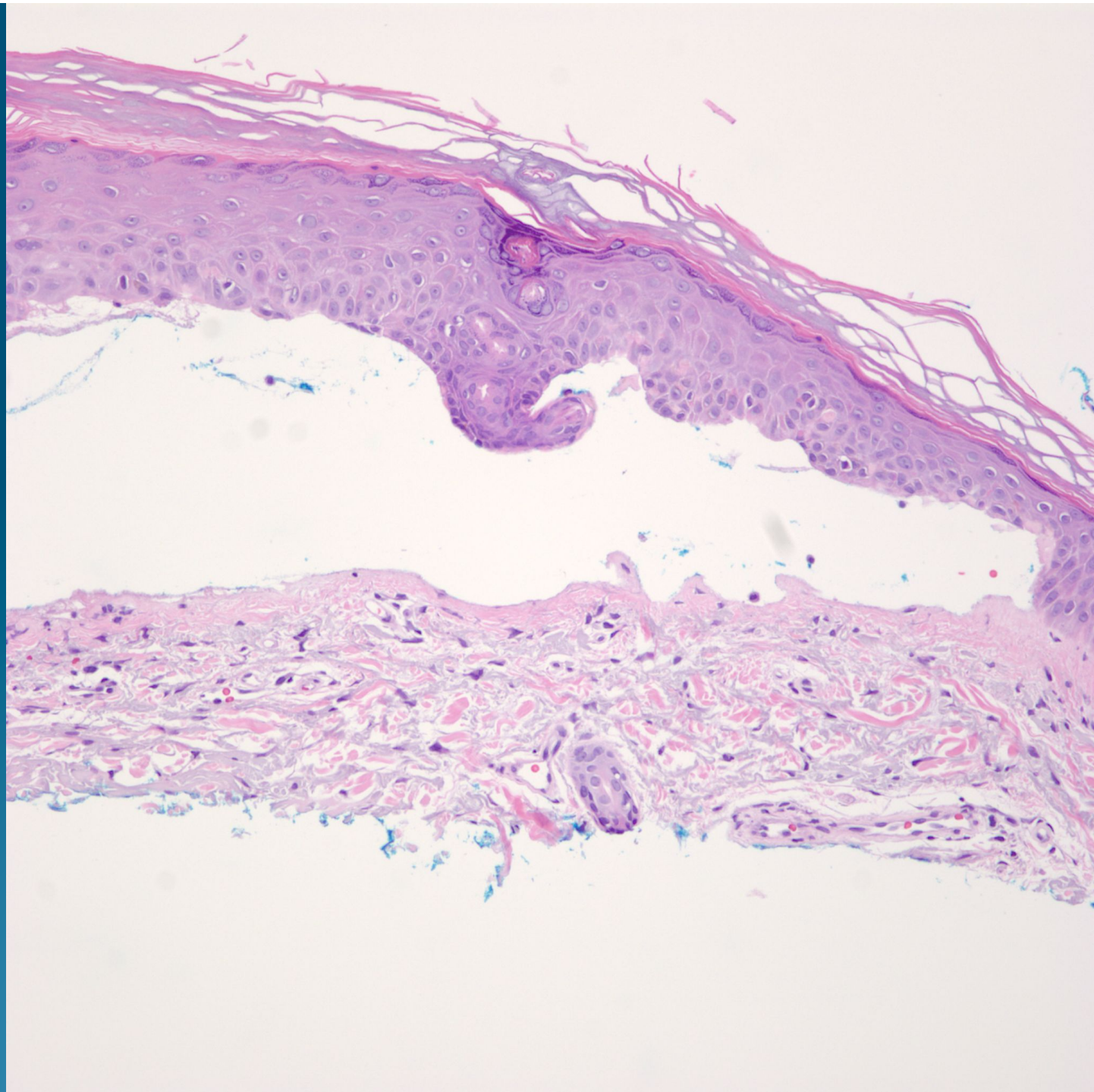
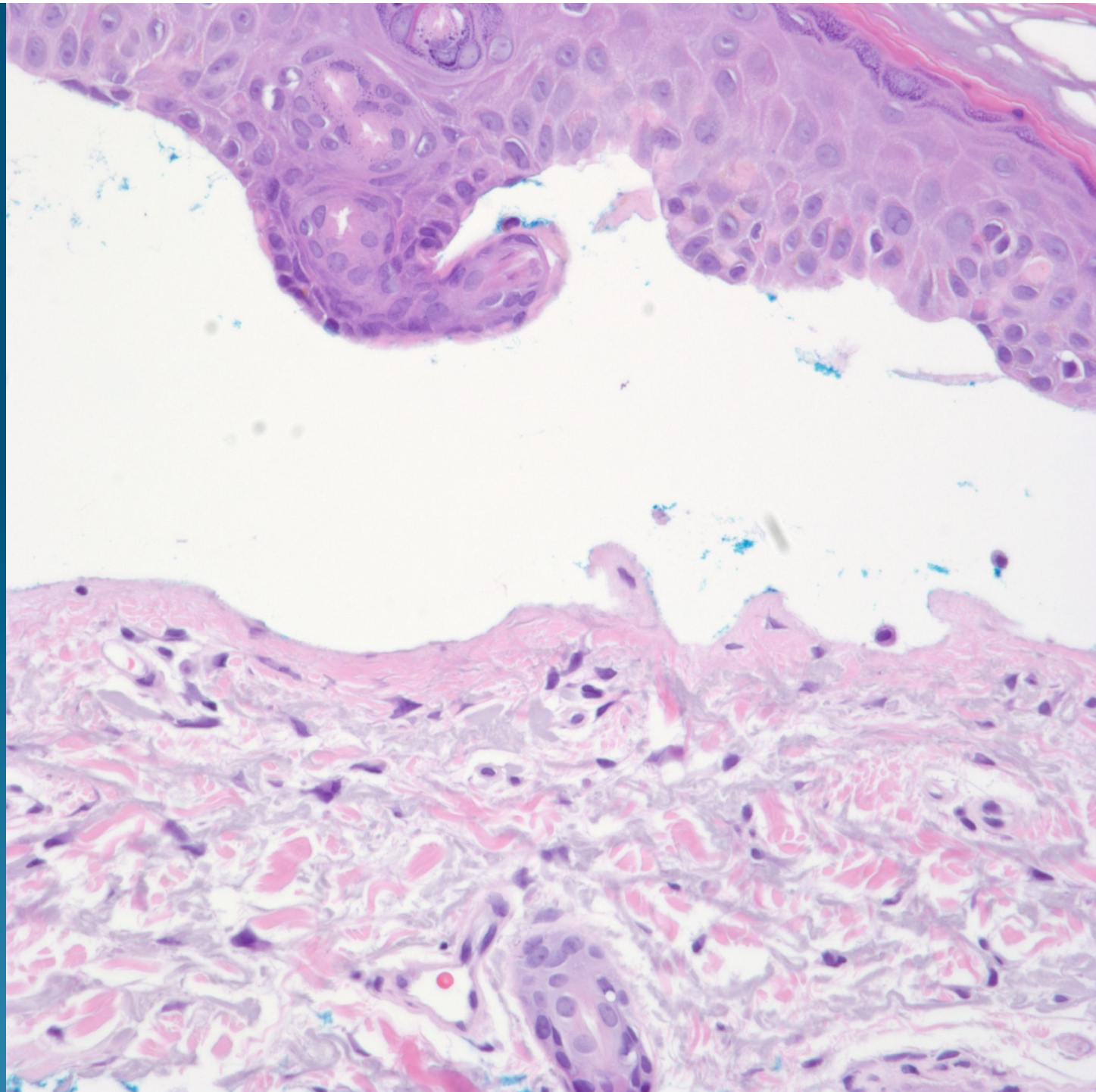








What is the best diagnosis?

- A. Porphyria cutanea tarda
- B. Bullous pemphigoid
- C. Dermatitis herpetiformis
- D. Bullous mastocytosis
- E. Coma blister

Porphyria Cutanea Tarda

Pearls



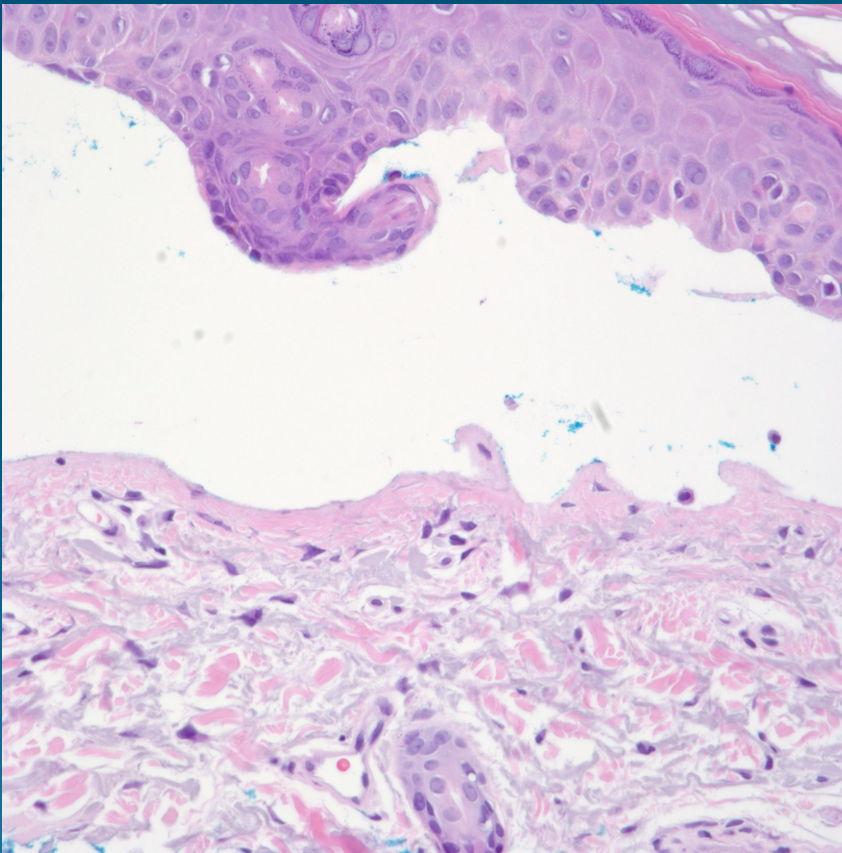

- Subepidermal bulla arising on sun damaged skin
- Minimal to absent inflammatory cell infiltrate
- May see festooning of the dermal papillae
- Occasional perivascular hyalinization